

# Tuberculosis of the sole of the foot: a rare clinical entity.

J Patel, Shrivastav

## Citation

J Patel, Shrivastav. *Tuberculosis of the sole of the foot: a rare clinical entity.* The Internet Journal of Surgery. 2009 Volume 22 Number 1.

## Abstract

An 18-year-old male patient presented to the surgical out-patient department with a history of a swelling of the right foot sole for one year, gradually increasing in size. On examination there was a 10x8x2cm growth over the right foot sole with multiple papillary projections throughout the surface of the growth and watery discharge. The inguinal lymph nodes were not palpable.

INVESTIGATION: Hb 11 g%, Tc 11000/cumm (N 65, L 35, B 0, M 0) ESR 40 mm/hour, chest x-ray:

PROVISIONAL DIAGNOSIS: VERRUCOUS CARCINOMA or WARTY TUBERCULOSIS.

The wedge biopsy from the lesion was suggestive of cutaneous tuberculosis. Tuberculosis of sole of foot is a rare entity even in developing countries. Diagnosis of tuberculosis requires a high index of suspicion. All cases of tuberculosis usually respond very well to anti-tubercular treatment.

## Figure 1

Figures 1 and 2: Tuberculosis of the foot



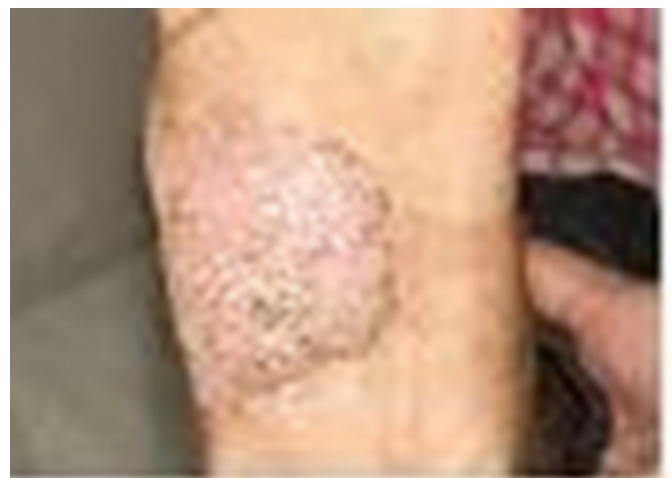

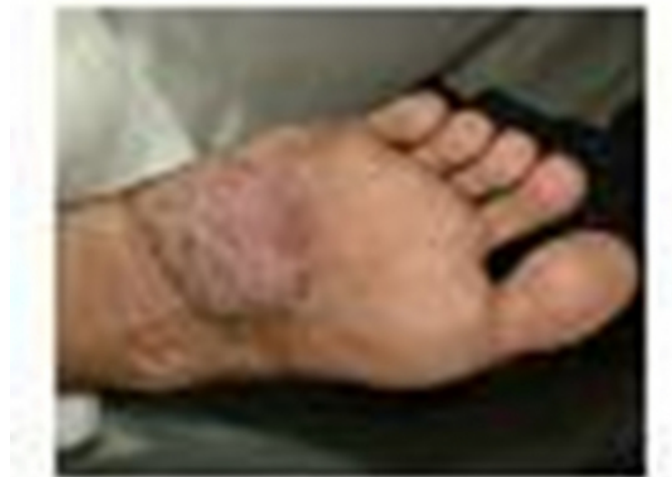

## References

1. Pomeranz M Keltz, Philip Orbuch, Jerome Shupack, RenaBrand. Mycobacteria and skin. In: Tuberculosis, 1st edition, 1996; 51: 657-667. Eds. William M Rom, Stuart Garay. Little Brown Company, London.
2. Gruber PC; Whittam LR; du Vivier A. Tuberculosis verrucosa cutis on the sole of the foot. CME Clin Exp Dermatol 2002; 27(3): 188-191 (ISSN: 0307-6938).
3. Mehregan Amir H. Predominantly mononuclear

granulomas. In: Pinkus Guide to Dermatohistopathology, 4th edition, 1986; 21: 254-55. Appleton Century Crofts, Connecticut.

4. Singh G. Lupus vulgaris in India. Ind J Dermatol,

Venereol & Leprology 1974; 40: 257-260.

5. William D Travis, Emmanuel Rubin, John L Farber. The Respiratory System. In: Pathology, 3rd ed. Eds. Emmanuel Rubin, ohn L Farber. Lippincott-Raven Philadelphia, 1999; pp. 606-607.

**Author Information**

**Jayesh Patel, MBBS, MS.**

Assistant Professor, PramukhSwami Medical College, Shri Krishna Hospital

**Shrivastav, MBBS, M.S., HOD**

Surgery Department,, PramukhSwami Medical College