

# Unusual Association Between Highly Myopic Strabismus And Orbital Tumor

S Makino, K Hozawa, R Kondo, M Kanai, H Suto, G Mawatari, K Ito

## Citation

S Makino, K Hozawa, R Kondo, M Kanai, H Suto, G Mawatari, K Ito. *Unusual Association Between Highly Myopic Strabismus And Orbital Tumor*. The Internet Journal of Ophthalmology and Visual Science. 2014 Volume 12 Number 1.

## Abstract

We present a case of highly myopic strabismus in a 70-year-old woman. The right eye was fixed in a position of extreme adduction, and ocular motility was severely restricted in all directions. Magnetic resonance imaging demonstrated that the posterior globe appeared to be dislocated from the muscle cone in the right eye. An orbital tumor was detected incidentally. To our knowledge, there are no previous reports of highly myopic strabismus associated with orbital tumor. We speculate that the orbital tumor may have exacerbated the outward dislocation of the right globe.

## INTRODUCTION

Axial high myopia sometimes gives rise to a particular type of strabismus, characterized by mechanical restriction in both abduction and sursumduction, resulting in esotropia and hypotropia. At the most advanced stage, the affected eye is so tightly fixed in an esotropic and hypotropic position that movement in any other direction is impossible. This condition has been called convergent strabismus fixus or myopic strabismus fixus. The posterior half of the globe is dislocated from the muscle cone. Recently, Yokoyama proposed the term "highly myopic strabismus" for this condition. 1, 2 In this study, we present an unusual case of highly myopic strabismus associated with orbital tumor in a 70-year-old woman.

## CASE REPORT

A 70-year-old woman with high myopia was referred to Jichi Medical University Hospital because of progressive esotropia of the right eye for the past year. The patient had no specific medical history. Best-corrected visual acuity was light perception and 1.2 in her right and left eyes, respectively. Slit-lamp examination showed cortical opacities in both lenses. Fundus examination showed myopic chorioretinal atrophy with staphyloma in the right eye; however, there was no specific abnormal finding in the left eye. The right eye was fixed in a position of extreme adduction, and ocular motility was severely restricted in all directions (Figure 1).

**Figure 1**

Ocular motility photographs of the patient in nine positions of gaze. The right eye was fixed in a position of extreme adduction, and ocular motility was severely restricted in all directions.



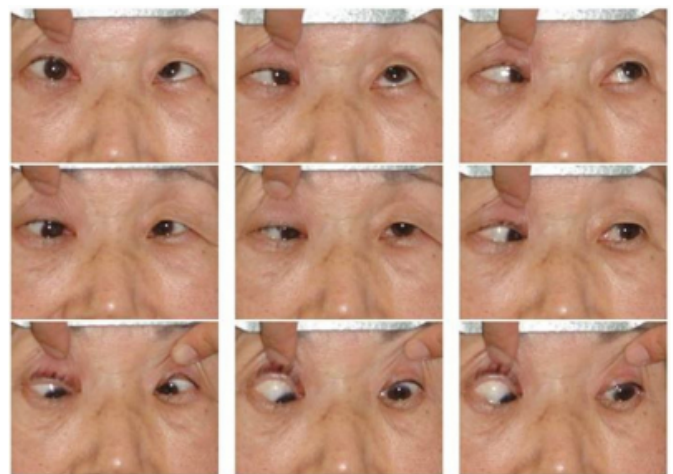

Ultrasonic B-scan echography (UD-8000, TOMEY, Nagoya, Japan) revealed staphyloma in the right eye (Figure 2a), but no abnormal findings were observed in the left eye (Figure 2b). The axial length was 29.5 mm in the right eye and 24.2 mm in the left eye.

Figure 2

Ultrasonic B-scan echography shows staphyloma in the right eye (a). No abnormalities are evident in the left eye (b).



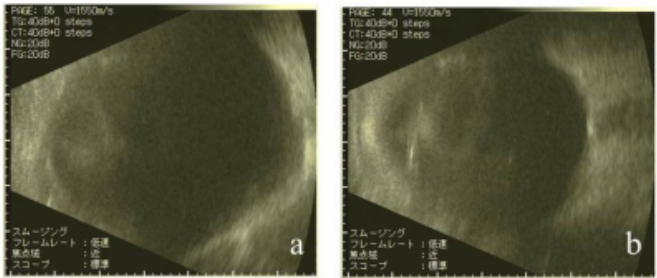

Magnetic resonance imaging (MRI) demonstrated that the posterior globe appeared to be dislocated from the muscle cone in the right eye (Figure 3). In addition, displacement of the lateral rectus muscle inferiorly was clearly visible. Furthermore, an irregularly shaped mass was detected in the right superonasal intra-orbital space.

Figure 3

Coronal T1-weighted MRI demonstrated that the globe appeared to be dislocated from the muscle cone. The lateral rectus muscle was displaced inferiorly. An irregularly shaped mass was detected in the superonasal intra-orbital space.



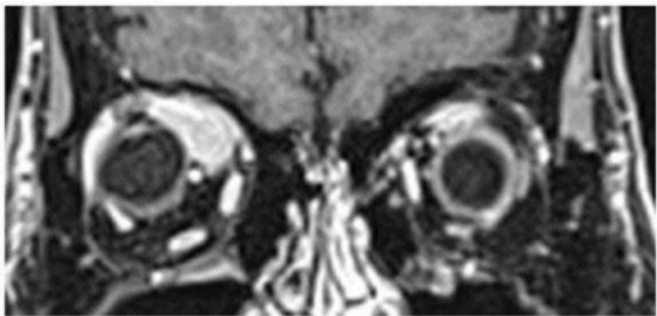

Axial T1-weighted images showed an isointense-signal tumor relative to muscle (Figure 4a). Axial T2-weighted images revealed that the tumor was mildly hyperintense relative to muscle (Figure 4b).

Figure 4a

MRI: (a) Axial T1-weighted image shows an oval isointense-signal tumor relative to muscle.



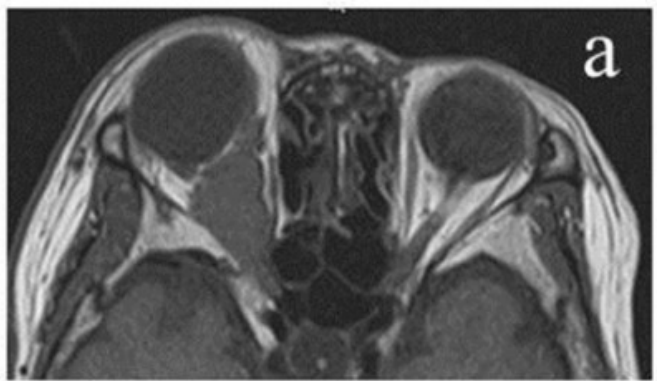

Post-contrast axial image using gadolinium-diethylenetriamine pentaacetic acid showed that the tumor enhanced heterogeneously (Figure 4c).

Figure 4b

MRI: (b) Axial T2-weighted image reveals that the tumor is mildly hyperintense relative to muscle.

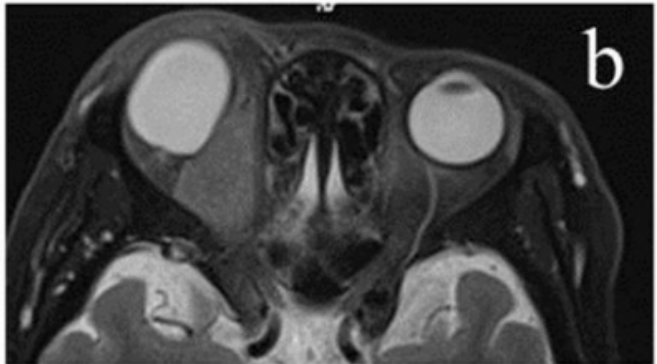

Figure 4c

MRI: (c) Post-contrast axial image shows that the tumor enhances heterogeneously.



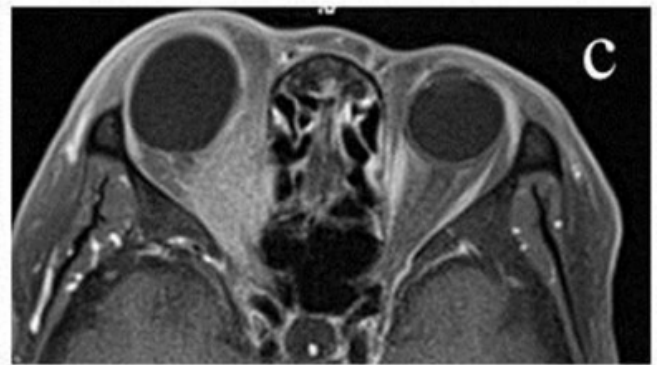

Based on these MRI findings, we speculated that the orbital tumor might be as schwannoma. We elected to follow-up the

patient with observation alone because surgery was not possible. The reported findings did not change at any point during the 1-year follow-up period.

### DISCUSSION

This case demonstrated an unusual association between highly myopic strabismus and orbital tumor. To our knowledge, there are no reports of highly myopic strabismus associated with orbital tumor.

Schwannomas are encapsulated, slowly progressive, benign proliferations of Schwann cells. 3

They are rarely found in the orbit and account for 0.7% to 2.3% of all histopathologically proven orbital tumors. 4, 5 Schwannomas most commonly arise from branches of the trigeminal nerve; however, they may arise from peripheral branches of the oculomotor, trochlear, and abducens nerves; parasympathetic and sympathetic fibers; and the ciliary ganglia. 3, 6-9

MR imaging features may be helpful in differentiating a schwannoma from other tumors.

Generally, schwannomas appear as isointense with respect to the extraocular muscle and cerebral gray matter on T1-weighted images and hyperintense on T2-weighted images. After the administration of intravenous contrast material, heterogeneous uptake is typically observed. 3, 4, 9 Based on these MRI findings, we speculated that this orbital tumor

might be a schwannoma.

Interestingly, this patient demonstrated progressive esotropia for one year prior to presenting at our clinic. We speculate that the orbital tumor may have exacerbated outward dislocation of the right globe.

### References

1. Yokoyama T: High myopia and strabismus fixus. Mechanism of development and surgical procedure. *Neuro-ophthalmol Jpn* 2011; 28: 287-295.
2. Yamaguchi M, Yokoyama T, Shiraki K: Surgical procedure for correcting globe dislocation in highly myopic strabismus. *Am J Ophthalmol* 2010; 149: 341-346.
3. Tailor TD, Gupta D, Dalley RW, Keene CD, Anzai Y: Orbital neoplasms in adults: clinical, radiologic, and pathologic review. *RadioGraphics* 2013; 33: 1739-1758.
4. Dulani S, Diagavane S, Lele S, Gaurkhede: A bilobed schwannoma in roof of orbit: A rare case report. *Case Reports in Ophthalmological Medicine* 2012; Article ID 139241, doi: 10.1155 / 2012/ 139241.
5. Shields JA, Bakewell B, Augsburger JJ, Flanagan JC: Classification and incidence of space-occupying lesions of the orbit. A survey of 645 biopsies. *Arch Ophthalmol* 1984; 102: 1606-1611.
6. Butt ZA, McNab AA: Orbital neurilemmoma: report of seven cases. *J Clin Neurosci* 1988; 5: 390-393.
7. Irace C, Davi G, Corona C, Candino M, Usai S, Gambacorta M: Isolated intraorbital schwannoma arising from the abducens nerve. *Acta Neurochir* 2008; 150: 1209-1210.
8. Hayashi Y, Watanabe T, Kita D, Hayashi Y, Takahira M, Hamada J: Orbital cystic schwannoma originating from the frontal nerve. *Case Reports in Ophthalmological Medicine* 2012; Article ID 604574, doi: 10.1155/2012/604574.
9. Zhang Z, Shi J, Yan GF, Fu L, Xian J: Value of MR imaging in differentiation between solitary fibrous tumor and schwannoma in the orbit. *AJNR* 2013; 34: 1067-1071.

**Author Information**

**Shinji Makino**

Department of Ophthalmology, Jichi Medical University  
Shimotsuke, Tochigi, Japan  
makichan@jichi.ac.jp

**Kozue Hozawa**

Department of Ophthalmology, Jichi Medical University  
Shimotsuke, Tochigi, Japan

**Reiko Kondo**

Department of Ophthalmology, Jichi Medical University  
Shimotsuke, Tochigi, Japan

**Mika Kanai**

Department of Ophthalmology, Jichi Medical University  
Shimotsuke, Tochigi, Japan

**Haruko Suto**

Department of Ophthalmology, Jichi Medical University  
Shimotsuke, Tochigi, Japan

**Go Mawatari**

Department of Ophthalmology, Jichi Medical University  
Shimotsuke, Tochigi, Japan

**Kanako Ito**

Department of Ophthalmology, Jichi Medical University  
Shimotsuke, Tochigi, Japan