Unexplained Digital Gangrene In A Preterm With Neonatal Hyperviscocity Syndrome

J Okeniyi, O Adegbehingbe, I Dedeke, O Olorunnisola, T Ogunlesi, L Oginni

Citation

J Okeniyi, O Adegbehingbe, I Dedeke, O Olorunnisola, T Ogunlesi, L Oginni. *Unexplained Digital Gangrene In A Preterm With Neonatal Hyperviscocity Syndrome*. The Internet Journal of Pediatrics and Neonatology. 2005 Volume 6 Number 1.

Abstract

We report a preterm baby of a hypertensive mother who had borderline polycythaemia but developed unexplained gangrene within 4 hours of delivery with auto-amputation of his left four medial fingers. Clinicians faced with cases of unexplained digital gangrene should consider neonatal hyperviscosity syndrome as a possible explanation.

INTRODUCTION

Polycythaemia (venous haematocrit greater than 65 percent), $_1$ often associated with neonatal hyperviscosity syndrome, occurs in 0.4-12% of neonates especially those small for gestational age (SGA). $_2$, $_3$ This follows increased foetal erythropoiesis secondary to hypoxia caused by placental insufficiency in such conditions as preeclampsia, eclampsia, primary renovascular disease, abruptio placenta, maternal diabetes, smoking, cyanotic congenital heart disease and in postdate pregnancy. $_4$

Symptoms are due to hypervolaemia, abnormal blood flow kinetics due to microthrombi, decreased tissue oxygenation and metabolic derangements such as hypoglycaemia and hypocalcaemia. 2, 5,6,7 Most times, the presenting features are neurological. 5 Thus, we find it imperative to report this case in whom rapid multiple digital gangrene was manifested which otherwise remained unexplained but for hyperviscosity.

CASE REPORT

On the 11th June, 2005 J.B, a low birth weight (1.5 kg), preterm (36 weeks gestation) baby was admitted into the neonatal Unit of the Wesley Guild Hospital, Ilesa, Nigeria with moderate asphyxia (APGAR scores; 4 1, 5 5) immediately following an emergency Caesarean section indicated by preeclampsia and diminished foetal movement. His 32-year-old Para 5 +2 mother, a non-diabetic hypertensive with a preceding second trimester spontaneous abortion and a previous fresh stillbirth was unbooked. He was SGA, plethoric, jittery and floppy with a weak cry but adysmorphic, acyanosed and afebrile (rectal temperature was

36.5 \pm C). The respiratory and cardiovascular findings were essentially normal. The liver was palpable to 3 cm below the costal margin. His limbs were normal with no amniotic bands. The only abnormalities observed at the age of 1 hour were mild polycythaemia (haematocrit 66%), profound hypoglycaemia (0.2 mmol/ L) and metabolic acidosis (bicarbonate 16 mmol/ L). Initial management included 25% then, 10% Dextrose in water infusion, intravenous Cefuroxime, vitamin K_1 , intranasal oxygen and incubator care.

However, by age 3 hours, when his activity and cry had improved, the left 4 medial fingers had bluish discolouration and were rapidly darkening. A diagnosis of hyperviscosity syndrome was made and partial exchange blood transfusion with 30mL of normal saline was done and the haematocrit reduced to 58%. Nonetheless, by age of 24 hours, the skin overlying the fingers sloughed off and active movements were lost. X ray of the hand showed no bony abnormality. By 28 hours the little finger was completely gangrenous (figure 1). Intravenous Metronidazole was added and he had Gamgee dressing of the hand. By 48 hours, all four medial fingers were completely gangrenous although the thumb remained normal. Clotting file was normal and the blood culture yielded no growth.

On the 8th day of life, he developed fever. Blood culture yielded Klebsiella species sensitive to Ciprofloxacin only and that was given for 14 days. Repeat blood cultures yielded no growth. His hospitalisation was subsequently uneventful. He was discharged home at age 34 days weighing 2.0 kg. Figure 2 shows the baby's affected limb at

discharge.

Figure 1: The baby with digital gangrene at age 28 hours.

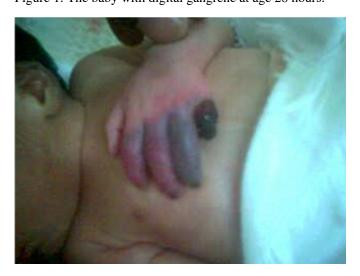

Figure 2Figure 2: The baby's affected limb at hospital discharge.

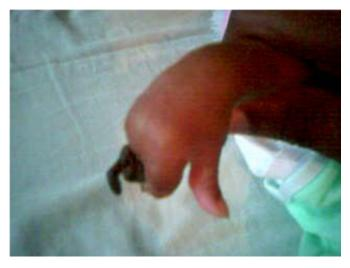

DISCUSSION

The index baby had polycythaemia with moderate birth asphyxia then developed rapid digital gangrene. However, his haematocrit being not so high, gives grounds for doubt about the underlying cause of the gangrene. Nonetheless, being low birth weight, preterm and SGA, plausibly aggravated the impact of thromboembolism. The anatomic distribution of the lesions is indicative of the event occurring along the ulnar artery. Polycythaemia and hyperviscosity are common neonatal problems though their symptomatology are non-pathognomonic. 1, 8Most affected babies are term or near-term 8 unlike our baby, a pretem. Diagnosis is largely based on hematocrit values and symptoms, 15233425 which can

range from subtle to severe, and not on measures of viscosity. $_8$ Yet, hematocrits are not routinely drawn in newborn. $_8$

Most neonatologists advocate dilution transfusions when the peripheral venous haematocrit is above 70% in the absence of symptoms. 354556 However, the severe and early digital gangrene in this case with the borderline polycythaemia being the only identifiable factor questions the logic in this principle. The poor maternal obstetric history and yet lack of no antenatal care worsened the baby's prognosis. 1, 6 Anticipation and prevention improves prognosis. 1, 5 Kanitkar and Gupta have advocated screening high risk babies, such as small for date, asphyxiated and infants of diabetics for polycythaemia at between 6 - 12 hours of age for early diagnosis and management to prevent complications. 5

Could this child have had some undetected inherited coagulopathy? This remote possibility exists but ours is a community that lacks the wherewithal for exoteric investigation. In the face of such rapid progression, salvation of gangrenous limbs may also be impossible even in technologically advanced communities where such investigative techniques abound. We are of the opinion that unexplained digital gangrene might be due to borderline neonatal polycythaemia. Thus, we believe that the benefits derivable from early and routine screen for polycythaemia among high-risk neonates and prompt saline dilution transfusions desire further investigation.

ACKNOWLEDGEMENT

We wish to thank the entire Nursing staff of the Neonatal Unit of the Wesley Guild Hospital, Ilesa for their assistance.

CORRESPONDENCE TO

Dr. John Akintunde Oladotun Okeniyi. Department of Paediatrics and Child Health, Obafemi Awolowo University, Ile-Ife, Nigeria. E-mail: akinyemiokes2@yahoo.com Tel: +234-803-4014280 Fax: +234-803-4014280

References

1. Lessaris KJ. Polycythemia of the newborn. eMedicine. http://www.emedicine.com/ped/topic2479.htm Date last updated: May 14, 2003, Date assessed: July 8, 2005.
2. Norman M, Fagrell B, Herin P Skin microcirculation in neonatal polycythaemia and effects of haemodilution. Interaction between haematocrit, vasomotor activity and perfusion. Acta Paediatr 1993; 82: 672 - 7.
3. Goorin AM. Polycythaemia. In: Cloherty JP, Stark AR (eds). Manual of neonatal care. 4th edition. Lippincott Raven. 1998; pp 466-70.

4. Deorari AK, Paul VK, Shresta L, Singh M. Symptomatic

Unexplained Digital Gangrene In A Preterm With Neonatal Hyperviscocity Syndrome

- neonatal polycythaemia: Comparison of partial exchange transfusion with saline versus plasma. Indian Pediatr 1995; 32: 1167-71.
- 5. Kanitkar M, Gupta A. Neonatal Polycythaemia. MJAFI 2004; 60: 196 - 7.
- 6. Clapp DW, Shannon KM, Phibbs RH. Polycythemia. In:
- Klaus MH and Fanaroff AA (eds). Care of the High-risk neonate 5th Edition. Philadelphia, WB Saunders, 2001; pp 473 4.
 7. Werner EJ. Neonatal polycythemia and hyperviscosity.
- Clinics in Perinatology. 1995; 22: 693-710. 8. Gordon EA. Polycythemia and hyperviscosity of the newborn. J Perinat Neonatal Nurs 2003; 17: 209 19.

Author Information

John A. O. Okeniyi

Lecturer, Department of Paediatrics and Child Health, Obafemi Awolowo University (OAU)

Olayinka Adegbehingbe

Lecturer, Department of Orthopaedics and Traumatology, Obafemi Awolowo University (OAU)

Iyabode O. F. Dedeke

Senior Registrar, Department of Paediatrics, Wesley Guild Hospital

Olumide Olorunnisola

Senior Registrar, Department of Othropaedics and Traumatology, Wesley Guild Hospital

Tinuade A. Ogunlesi

Senior Registrar, Department of Paediatrics, Wesley Guild Hospital

Lawrence M. Oginni

Associate Professor, Department of Orthopaedics and Traumatology, Obafemi Awolowo University (OAU)