

Superior Mesenteric Artery Syndrome (SMAS); Case Report and Literature Review

A Mohamed, M Awami, N Bhat, N Hassan

Citation

A Mohamed, M Awami, N Bhat, N Hassan. *Superior Mesenteric Artery Syndrome (SMAS); Case Report and Literature Review*. The Internet Journal of Surgery. 2008 Volume 20 Number 1.

Abstract

Superior mesenteric artery syndrome (SMAS) is a rare condition caused by compression of the transverse portion of the duodenum between the superior mesenteric artery (SMA) and the aorta, causing symptoms of duodenal outflow obstruction. We report a case of superior mesenteric artery syndrome in a 19-year-old female associated with rapid loss of weight and resulting in severe duodenal compression that necessitated surgical treatment.

INTRODUCTION

Superior mesenteric artery syndrome is a rare condition first described by Rokitansky in 1861. The condition results from a reduced angle between the artery at its origin from the abdominal aorta and the transverse third part of the duodenum causing duodenal obstruction. Diagnosis of the syndrome depends on high index of suspicion, augmented by the radiological features of the syndrome. Treatment can either be conservative or operative, depending on the severity of the condition.

CASE REPORT

A 19-year-old female presented to the out-patient department of King Fahad Medical City with a two-year history of recurrent abdominal pain associated with feeling of fullness and vomiting after meals together with progressive loss of weight (>40kg) in 2 years. On examination, she was emaciated with a body weight of 22kg. Her vital signs were within the normal limits. The abdominal examination revealed a slightly distended abdomen with positive succussion splash. Laboratory investigations were normal. Barium follow-through showed a grossly distended stomach reaching down to the pelvis (figures 1-2).

Figure 1

Figures 1 and 2 showing a grossly distended stomach

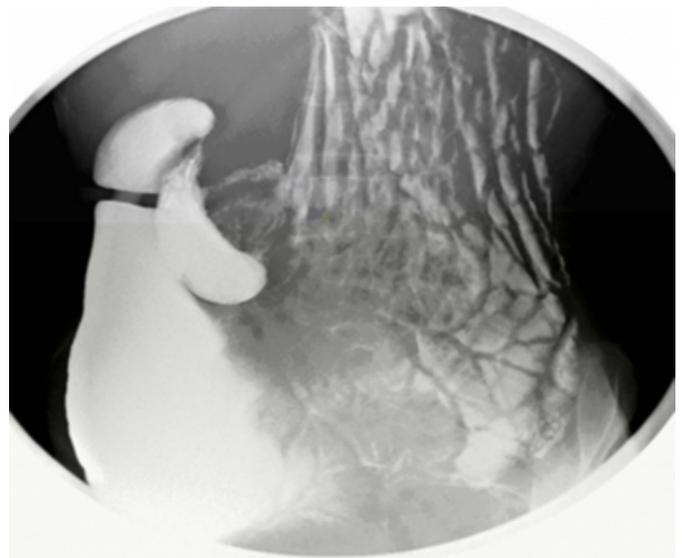

Figure 2



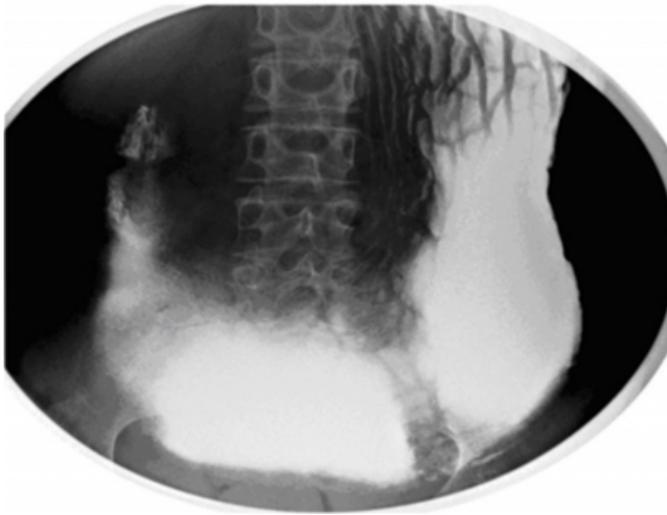

There was also a delay in gastric emptying demonstrated in a plain x-ray taken 3 days after the barium follow-through (figure 3).

Figure 3

Figure 3 showing remaining barium in the small bowel and the caecum 3 days after the barium follow-through



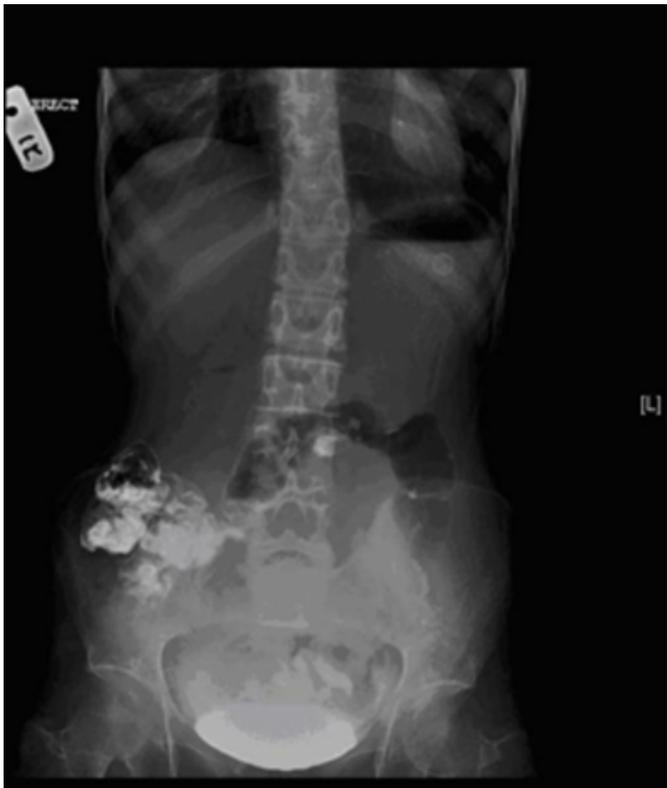

A reconstructed MRA examination was tailored especially for the evaluation of the angle of the superior mesenteric artery. The angle was measured and was varying from 17-18 degrees. The third part of the duodenum was seen to be

getting compressed by the superior mesenteric artery. Apart from the angle of the superior mesenteric artery, the thin built of the patient presumably further contributed to this obstruction with closer apposition of the superior mesenteric artery to the anterior area of the third part of the duodenum when it passes behind the superior mesenteric artery. The artery was quite away from the aorta and not in the same line as the aortic access, and the direction of the superior mesenteric artery was more towards the right side (figure 4).

Figure 4

Figure 4 showing the narrow angle of the superior mesenteric artery (red arrow)



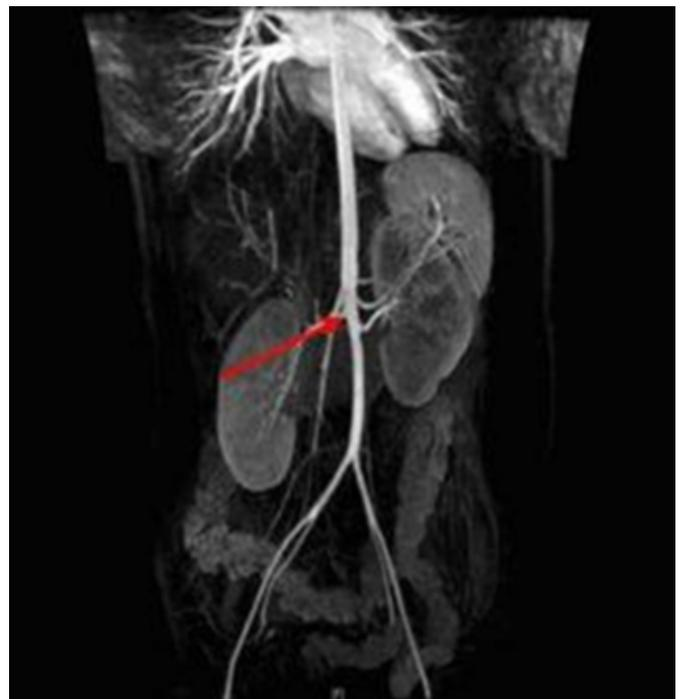

After the necessary pre-operative preparations including frequent gastric washout, the patient was taken for a laparotomy through a midline incision. The stomach was found to be atonic, grossly dilated and reaching down into the pelvis (figure 5).

Figure 5

Figure 5: Atonic stomach, grossly dilated and reaching down to the pelvis



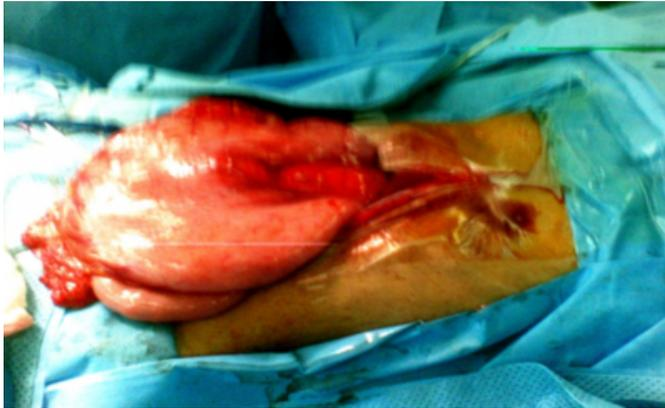

The first and the second parts of the duodenum were also dilated with abrupt narrowing of the duodenum distal to the origin of the superior mesenteric artery (figure 6).

Figure 6

Figure 6: The first and second parts of the duodenum were dilated with abrupt narrowing of the duodenum distal to the origin of the superior mesenteric artery



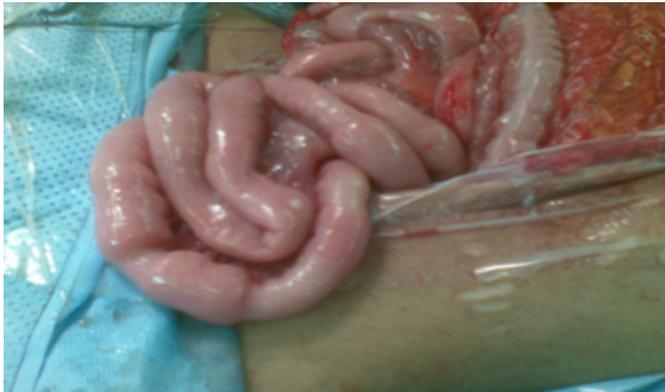

The duodenum was completely mobilized taking care not to injure the artery. An intra-operative enteroscopy was done through a small distal enterostomy at the proposed site of the duodenojejunostomy to exclude a mucosal web and demonstrate the coinciding of the internal narrowing of the duodenum with the site of the artery. The ligament of Treitz and all adhesions around the area were divided (figure 7).

Figure 7

Figure 7: Ligament of Treitz and all adhesions around the area were dissected.



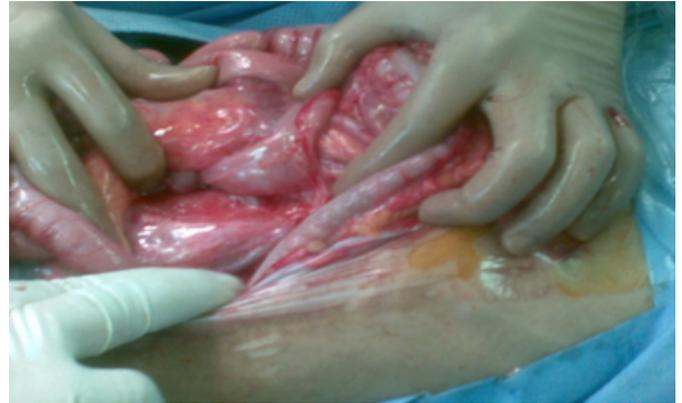

A side-to-side duodenojejunostomy was done, stented with a long nasogastric tube passed across the anastomosis into the narrowed bowel (figure 8).

Figure 8

Figure 8: Side-to-side duodenojejunostomy



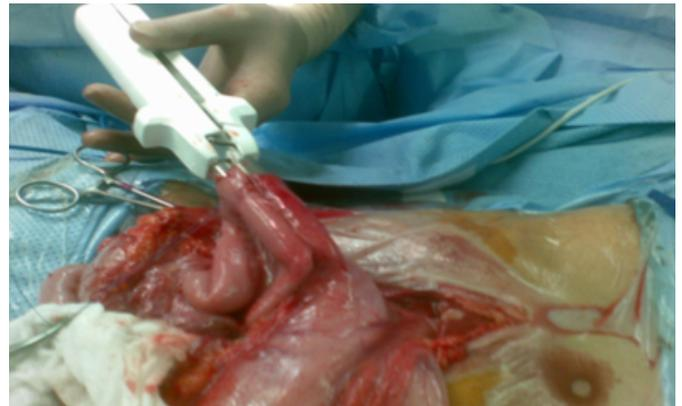

The patient did well in the post-operative period. A barium meal done on the 7th post-operative day showed no evidence of obstruction or leakage. The patient was discharged in good health on the 10th postoperative day with a follow-up appointment in the outpatient clinic.

DISCUSSION

The superior mesenteric artery (SMA) arises from the anterior surface of the abdominal aorta, just inferior to the origin of the celiac trunk, and supplies the intestine from the lower part of the duodenum through two-thirds of the transverse colon, as well as the pancreas.

Superior mesenteric artery (SMA) syndrome is a rare cause of upper gastrointestinal obstruction (1). Only 400 cases have been reported in the medical literature (2).

The SMA usually forms an angle of approximately 45° (range, 38-56°) with the abdominal aorta, and the third part of the duodenum crosses caudal to the origin of the SMA, coursing between the SMA and aorta. Any factor that sharply narrows the aortomesenteric angle to approximately 6-25° can cause entrapment and compression of the third part of the duodenum as it passes between the SMA and aorta, resulting in SMA syndrome. There are several factors that can decrease the acuity of the angle between the aorta and SMA; the most common is significant weight loss leading to loss of the mesenteric fat pad. As a result, SMA syndrome has most often been described in patients with severe, debilitating illnesses, such as malignancy or malabsorption syndromes. It has also been described in a variety of other disorders associated with extreme weight loss including anorexia nervosa, trauma or burns, spinal cord injury and paraplegia, and after prolonged bed rest (3-4). Other causes include high insertion of the duodenum at the ligament of Treitz, a congenitally low origin of the SMA and compression of the duodenum caused by peritoneal adhesions, due to duodenal malrotation (5-6).

The syndrome was first described by Von Rokitansky in 1861. He defined it as “a syndrome characterized by intermittent emesis with copious bile-stained material in asthenic people resulting from compression of the duodenum between the aorta and the superior mesenteric artery” (7). It was popularized later by Wilkie who published the first comprehensive series of 75 patients in 1927 (8). It is also known as cast syndrome and arteriomesenteric duodenal compression (9).

Diagnosis depends on high index of suspicion since symptoms can be non-specific. The syndrome usually affects young females (10 to 39 years). The symptomatology is commonly chronic, with epigastric pain, bloating after meals, and vomiting. An acute presentation is uncommon (10).

The clinical diagnosis can be confirmed by radiologic studies in 95% of cases (11). Historically, barium meal and arteriography were used as diagnostic tools (12) but more recently, CT, CT-angiography and magnetic resonance imaging (MRI) have been used and shown higher diagnostic sensitivity (13)

Criteria were established for the diagnosis of SMAS. These criteria include dilatation of the first and second portions of the duodenum, abrupt vertical and oblique compression of the mucosal folds, antiperistaltic flow of barium proximal to

the obstruction producing to-and-fro movements, and delay in transit of 4 to 6 hours through the gastroduodenal region (14).

Arteriographic criteria include a significantly decreased aorto-SMA angle of 6° to 25° (NL=45°) and a shortened aortomesenteric distance of 2 to 8mm (NL=10 to 20mm) (15).

Conservative management is the rule for acute cases (16). Conservative treatment includes adequate nutrition, G.I. decompression and proper positioning after eating. Prokinetic drugs like metoclopramide or cisapride may be helpful. Surgery is indicated for chronic cases and failure of conservative management. Historically, a gastrojejunostomy was used to treat SMAS. This procedure has largely been abandoned due to associated complications including dumping syndrome, blind loop syndrome, and marginal ulceration (17). Cleavage of the ligament of Treitz, first described by Strong in 1958 (18), is another option, enabling the duodenum to drop away from the apex of the sharpened aorto-mesenteric angle (19) and it has been used successfully in many cases. In 1961, Martorell demonstrated its success on a 35-year-old man with SMAS (20). The major advantage of the procedure is the avoidance of a gastrointestinal anastomosis.

The most common operation for SMA syndrome, duodenojejunostomy, was first proposed in 1907 by Bloodgood (21). This open surgery involves the creation of an alternate route between the duodenum and the jejunum, (22) bypassing the compression caused by the AA and the SMA.

Laparoscopic duodenojejunostomy for the management of SMA has also been described in the literature.(23) On July 30, 2008, the world's first robotically-assisted intestinal bypass surgery for a patient with superior mesenteric artery (SMA) syndrome was announced by the London Health Sciences Centre in a 16-year-old girl (24).

Gastroparesis after correction surgery is a frequently encountered problem related to gastric and duodenal atony. Although the presence of such persistent symptoms has been described in the literature, there is little information on their management (25).

CONCLUSION

Superior mesenteric artery syndrome (SMAS) is a rare condition caused by compression of the transverse portion of

the duodenum between the superior mesenteric artery (SMA) and the aorta. Symptoms are non-specific and the diagnosis depends on high index of suspicion. MRA, being not invasive, is rapidly replacing the arteriogram in confirming the diagnosis. Conservative management may be sufficient in early cases. Duodenojejunostomy is the surgical treatment of choice.

CORRESPONDENCE TO

Dr. ABBAS A. R. MOHAMED
Consultant General Surgeon
Head of General Surgery Unit
KFMC, RIYADH, K.S.A
Email: abbas_ar@hotmail.com

References

1. Palanivelu C, Rangarajan M, Senthilkumar R, Parthasarathi R, Jani K. Laparoscopic duodenojejunostomy for superior mesenteric artery syndrome. *J Soc Laparoendoscopic Surgeon* 2006; 10: 531-4.
2. Roy A, Gisel JJ, Roy V, Bouras EP. Superior mesenteric artery (Wilkie's) syndrome as a result of cardiac cachexia. *J Gen Intern Med* 2005; 20: 3-4.
3. Pentlow BD, Dent RG. Acute vascular compression of the duodenum in anorexia nervosa. *Br J Surg* 1981; 68: 665.
4. Laffont I, Bensmail D, Rech C, et al. Late superior mesenteric artery syndrome in paraplegia: case report and review. *Spinal Cord* 2002; 40: 88.
5. Wilkie DPD. Chronic duodenal ileus. *Am J Med Sci* 1927; 173: 643-649.
6. Ortiz C, Cleveland RH, Blickman JG, et al. Familial superior mesenteric artery syndrome. *Pediatr Radiol* 1990; 20: 588-589
7. Bermas H, Fenoglio ME. Laparoscopic management of superior mesenteric artery syndrome. *SLS* 2003; 7: 151-153
8. Avinash Shetty (2006-07-16). "Superior Mesenteric Artery Syndrome". eMedicine. WebMD. <http://www.emedicine.com/ped/topic2175.htm>. Retrieved on 2008-04-09
9. Muhammad IA, Jonathan GF. Prolonged gastroparesis after corrective surgery for Wilkie's syndrome: a case report. *J Med Case Reports* 2008; 2: 109.
10. Kaushik R, Attri AK. Acute superior mesenteric artery syndrome. *Indian Pediatr* 2003; 40: 1014-15.
11. Hearn JB. Duodenal ileus with special reference to superior mesenteric artery compression. *Radiology* 1966; 86: 305.
12. Goin LS, Wilk SP. Intermittent arteriomesenteric occlusion of the duodenum. *Radiology* 1958; 67: 729-733.
13. Mansberger AR Jr, Hearn JB, Byers RM, Fleisig N, Buxton RW. Vascular compression of the duodenum. Emphasis on accurate diagnosis. *Am J Surg* 1968; 115: 89-96. doi: 10.1016/0002-9610(68)90134-7.
14. Hines JR, Gore RM, Ballantyne GH. Superior mesenteric artery syndrome: Diagnostic criteria and therapeutic approaches. *Am J Surg* 1984; 148: 630-632.
15. Baltazar U, Dunn J, Floresguerra C, Schmidt L, Browder W. Superior mesenteric artery syndrome: An uncommon cause of intestinal obstruction. *South Med J* 2000; 93: 606-608.
16. Palanivelu C, Rangarajan M, Senthilkumar R, Parthasarathi R, Jani K. Laparoscopic duodenojejunostomy for superior mesenteric artery syndrome. *J Soc Laparoendoscopic Surgeons* 2006; 10: 531-4.
17. Geer DA. Superior mesenteric artery syndrome. *Mil Med* 1990; 155: 321-323.
18. Strong EK. Mechanics of arteriomesenteric duodenal obstruction and direct surgical attack upon etiology. *Ann Surg* 1958; 148: 725-730.
19. Laffont I, Bensmail D, Rech C, Prigent G, Loubert G, Dizien O. Late superior mesenteric artery syndrome in paraplegia: case report and review. *Spinal Cord* 2002; 40: 88-91.
20. Martorell R, Guest M. Operative treatment of the superior mesenteric artery syndrome. *Am Surg* 1961; 27: 681-685.
21. Baltazar U, Dunn J, Floresguerra C, Schmidt L, Browder W. Superior mesenteric artery syndrome: an uncommon cause of intestinal obstruction. *South Med J* 2000; 93: 606-8. PMID 10881780.
22. "Duodenojejunostomy". The Free Dictionary. Farlex. <http://medical-dictionary.thefreedictionary.com/duodenojejunostomy>. Retrieved on 2008-04-09.
23. Selami S, Hayrunisa K, Arzu A, Gulsen E, Haluk GB. Incomplete duodenal obstruction in a newborn. *Indian J Paediatr* 2006; 73: 364-6.
24. London Health Sciences Center. World's first robotically-assisted intestinal bypass surgery for a patient with superior mesenteric artery syndrome (SMA) syndrome, www.lhsc.on.ca/About_Us/LHSC/Media_Room/Media_Rel_eases/2008/October_22.htm.
25. Shukla RC, Pathak R. Superior mesenteric artery syndrome: case report. *Nepal Med Coll J* 2008; 10: 144-145.

Author Information

Abbas Ar Mohamed, MBBS, FRCSI, FICS

Consultant General and Laparoscopic Surgeon, Department of Surgical Specialties, King Fahad Medical City

Majid Al Awami, MD, FACS

Consultant General and Vascular Surgeon, Department of Surgical Specialties, King Fahad Medical City

Nadeem A. Bhat, MBBS, MRCSed

Department of Surgical Specialties, King Fahad Medical City

Nadeem Hassan, MD

Consultant, Gastroenterology, Department of Gastroenterology, King Fahad Medical City