Case Of The Month

O Wenker

Citation

O Wenker. Case Of The Month. The Internet Journal of Radiology. 1999 Volume 1 Number 1.

Abstract

WHAT DOES THIS OLD X-RAY SHOW?

Figure 1

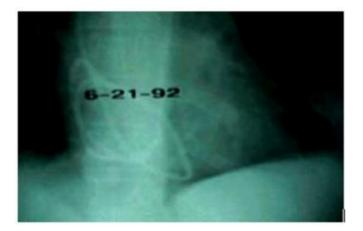

ANSWER

The chest X-ray shows a knotted pulmonary artery catheter in the right ventricle.

Cardiac surgery was necessary to remove this PA catheter (shown in image below)

Figure 3

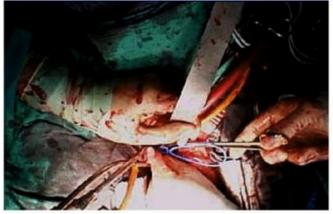

The knotted pulmonary catheter after removal from the right ventricle: Figure 4



This case was first published on the educational multimedia CD-ROM "Central Venous Catheters" distributed by Cook Critical Care Inc.

{image:4}

http://www.cookgroup.com/cook_critical_care/blocker.html

References

Author Information

Olivier C. Wenker, MD, DEAA

Associate Professor of Anesthesiology and Critical Care, MD Anderson Cancer Center, The University of Texas