

Unusual Presentation Of Sebaceous cysts of scrotum

S Dindyal, P Kumaraswamy, W McAllister

Citation

S Dindyal, P Kumaraswamy, W McAllister. *Unusual Presentation Of Sebaceous cysts of scrotum*. The Internet Journal of Urology. 2007 Volume 5 Number 2.

Abstract

A 68 year old man was admitted with an acute confusional state. Incidental findings on examination were multiple painless, pedunculated lesions within the scrotal skin. They contained a characteristic punctum and some of them expelled a cheesy discharge. A scrotal ultrasound scan was normal and the masses were diagnosed as sebaceous cysts. Sebaceous cysts of the scrotum are not uncommon, but this was a rare presentation.

Figure 1



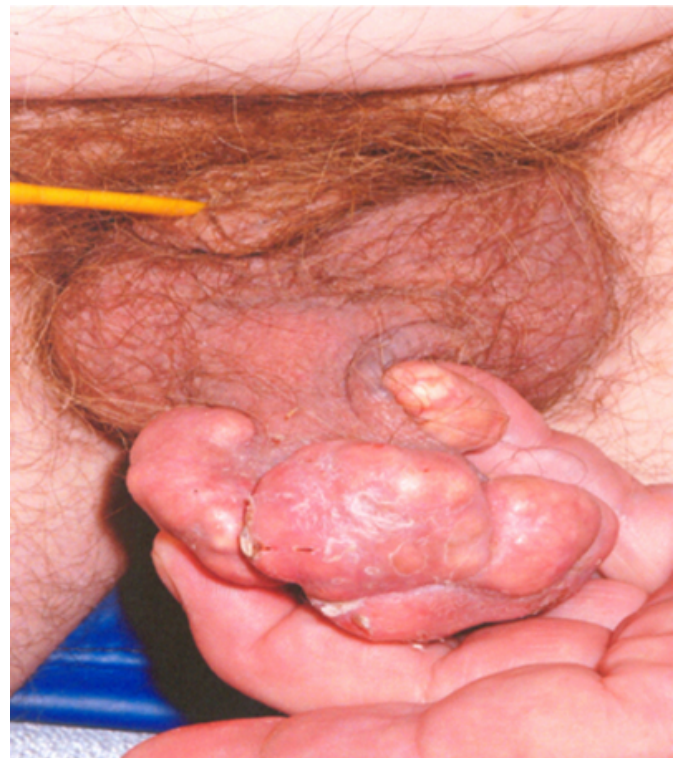

References

Author Information

Shiva Dindyal

Pre-registration House Officer, Department of Respiratory Medicine , The Royal Surrey County Hospital

Prakash Kumaraswamy

senior house officer, Department of urology, St Bartholomew's

William McAllister, Consultant

Department of Respiratory Medicine, The Royal Surrey County Hospital