

# Cytomegalovirus Colitis in an Immunocompetent Host: A Case Report And Review Of The Literature

N Szary, V Kuwajima, P Jiang, S Puli, J Bragg, M Bechtold

## Citation

N Szary, V Kuwajima, P Jiang, S Puli, J Bragg, M Bechtold. *Cytomegalovirus Colitis in an Immunocompetent Host: A Case Report And Review Of The Literature*. The Internet Journal of Gastroenterology. 2007 Volume 7 Number 1.

## Abstract

CMV is a common pathogen worldwide. Clinically significant CMV infection is mostly seen in the context of immunosuppression, whether congenital, acquired, or iatrogenic. In the recent past, however, an increasing number of moderate-to-severe cases of colitis have been described among immunocompetent patients, both adults and children. We describe a rare case of CMV reactivation in an immunocompetent post-surgical host. Many factors, such as pain and poor nutrition, are common after surgery and have been shown in the literature to weaken the immune system. We propose that the post-surgical state may be a significant risk factor for the reactivation of CMV infection.

## INTRODUCTION

Cytomegalovirus (CMV) is an extremely common pathogen worldwide, in which 40-100% of the world's population estimated to be seropositive, especially those in developing countries. <sup>1</sup> In the United States, 50-80% of adults are infected by the age of 40 years. <sup>2</sup> CMV usually affects patients with weaker immune systems, whether from chronic immunosuppressive diseases (HIV, leukemia) or immunosuppressive medications for the treatment of autoimmune diseases or cancers. However, CMV infections may also affect individuals who are immunocompetent, those lacking a congenital or acquired immunodeficiency, transplant, or immunosuppressive medication. <sup>3,4</sup>

CMV infections in immunocompetent hosts range from asymptomatic to CMV-induced mononucleosis, pneumonitis, or hepatitis, with asymptomatic predominating. <sup>4,5</sup> CMV affects many different organ systems, including the GI tract. <sup>6</sup>

Gastrointestinal CMV infection has been mostly described in immunosuppressed patients with luminal disease, such as colitis or esophagitis, being the most commonly observed entity. <sup>7</sup> However, an increasing number of moderate-to-severe cases of colitis have been described in immunocompetent patients, both adults and children.

<sup>8,9,10,11,12,13,14</sup> This case represents a rare but serious condition of CMV colitis in an immunocompetent patient.

## CASE REPORT

Patient was a 63 year-old male with a past medical history of abdominal aortic aneurysm, hyperlipidemia, and morbid obesity who was admitted for repair of an enlarging abdominal aneurysm. Intra-operatively, the procedure was complicated by a loss of 3 liters of blood. Post-operatively, the patient was taken to ICU, where he was noted to have a SBP of 66 mmHg and hemoglobin of 6.3 g/dL. Due to the lack of clinical response to fluid boluses and multiple pRBC transfusions, the patient underwent exploratory laparoscopy. A 4 liter hemoperitoneum was discovered. Post-operatively, he returned to ICU on mechanical ventilation and vasopressors. Soon thereafter, he developed acute renal failure requiring hemodialysis. Nutritional goals were accomplished through nasogastric tube feeding.

Subsequently, he was started on vancomycin and piperacillin-tazobactam for possible ventilator-associated pneumonia. On hospital day #8, he experienced loose green-brown stools and elevated post-feed residuals. Laboratory data revealed an elevated WBC count (23,400/cm<sup>2</sup>), BUN (62 mg/dL), Cr (6.2 mg/dL), total bilirubin (2.7 mg/dL), alkaline phosphatase (125 IU/L), AST (79 IU/L), and BNP (541 pg/mL), and a decreased hgb (9.2 g/dL), sodium (130 mEq/L), and albumin (2.1 g/dL). Stool Clostridium difficile toxin was negative. Patient was started on metronidazole based upon high suspicion for C. difficile or ischemic colitis with improvement in the diarrhea and leukocytosis.

On hospital day #27, the diarrhea returned. The WBC count

trended upward to 23,800/cm<sup>2</sup>. Stool C. difficile toxin assays were again negative. Patient underwent flexible sigmoidoscopy on hospital day #29 demonstrating diffuse mucosal erythema and edema, numerous erosions, and whitish exudates. (Figure 1) Histopathology demonstrated ulcerations with granulation tissue and mixed inflammation with frequent stromal cells containing intranuclear and cytoplasmic inclusions, suggestive of cytomegalovirus. (Figure 2) Iron stains were positive for hemosiderin-laden macrophages. Although serum CMV IgG was positive, serum CMV IgM was found to be negative. He was started on ganciclovir with significant improvement in diarrhea.

After several months in the ICU, during which time the patient experienced multiple wound infections and several bouts of sepsis, the family decided to withdrawal cardiopulmonary support.

**Figure 1**

Figure 1: Endoscopic images of ulcerated and friable mucosa in the sigmoid colon on flexible sigmoidoscopy.



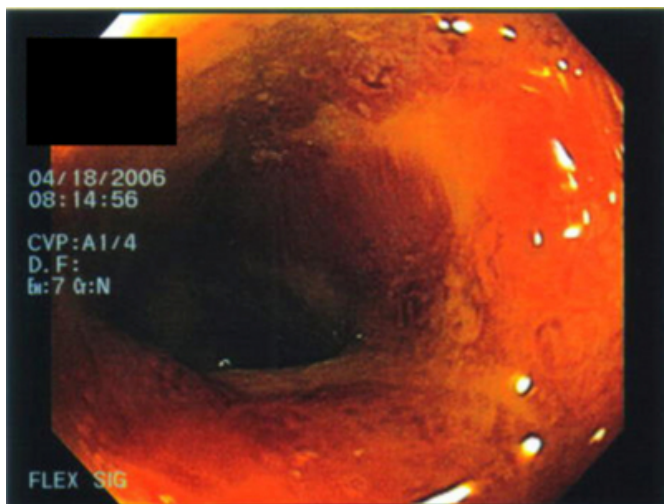

**Figure 2**

Figure 2: Histopathological specimens revealing large cells with eosinophilic intranuclear and intracytoplasmic inclusions (black arrows), indicative of CMV.



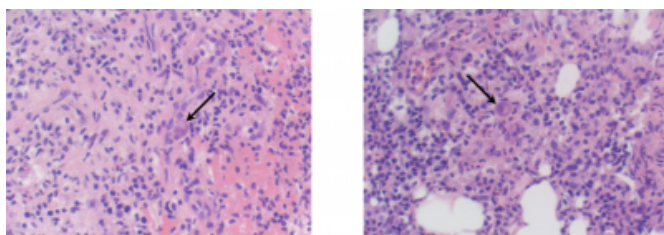

**DISCUSSION**

CMV colitis is a rare disease in immunocompetent hosts,

with only 43 cases identified in the English literature.<sup>3</sup> CMV colitis may be the result of primary infection or secondary reactivation. Whether primary infection or secondary reactivation, CMV induces ulcerations of colonic mucosa resulting in systemic symptoms, such as abdominal pain and fever.<sup>9</sup> The inflamed colonic mucosa may result in diarrhea, which may become bloody as the ulcerations become deeper and erode into colonic blood vessels.<sup>10</sup> CMV also promotes the formation of micro-thrombi, leading to subsequent ischemic damage.<sup>15</sup> The diagnosis may be obtained by colonoscopy with biopsies.<sup>16</sup> Upon direct visualization by colonoscopy, inflammation with focal mucosal hemorrhage, edematous folds, and polypoid lesions may be seen.<sup>16</sup> Histological specimens may show intranuclear inclusion bodies, indicative of the virus replicating in the nucleus rather than the cytosol. These inclusions are also known as “owl's eye” bodies, which stain dark pink on H&E stains.<sup>17</sup>

Treatment of CMV colitis in immunocompetent patients is based mostly on case reports due to no randomized control studies being published. Treatment with ganciclovir for 2-3 weeks should be sufficient for resolution of colitis.<sup>18,19,20</sup> Ganciclovir treatment may also result in dose-related granulocytopenia and mental confusion which may affect treatment. The risks and benefits of treatment must be considered in each individual. If induction fails with ganciclovir, foscarnet may be utilized.<sup>21</sup>

This case represents a rare reactivation of CMV in an immunocompetent post-surgical host. The patient's reactivation of CMV may have been related to the turbulent post-surgical course. Potential risk factors for decreased survival in patients with CMV colitis have been identified, including age (> 55 years-old), male gender, renal failure, diabetes mellitus, and untreated non-heme carcinoma (pancreatic or colonic).<sup>3</sup> While this patient had three of the risk factors (age, male, and renal failure), his post-surgical state may have been the most significant risk factor. Studies have shown that pain and poor nutrition following surgery can weaken the immune system.<sup>22</sup> In this case, our patient experienced invasive surgery and infection, as well as older age, male sex, and renal failure, contributing to his CMV reactivation.

In conclusion, reactivation of CMV in immunocompetent patients is a rare event. This case not only represents an uncommon pathological entity, but the potential for a rare inciting event, the post-surgical state. For those patients experiencing diarrhea after surgery, the differential diagnosis

should include CMV colitis as well as the more common etiologies.

## **CORRESPONDENCE TO**

Matthew L. Bechtold MD Division of Gastroenterology  
Department of Internal Medicine University of Missouri  
Health Sciences Center One Hospital Drive MA410, DC  
043.00 Columbia, MO 65212 Telephone (573) 882-1013  
Fax (573) 884-4595 bechtoldm@health.missouri.edu

## **References**

1. Krech U. Complement-fixing antibodies against cytomegalovirus in different parts of the World Bull World Health Organ 1973;49(1):103-6.
2. Centers for Disease Control and Prevention. Department of Health and Human Services. <http://www.cdc.gov/cmV/facts.htm>.
3. Galiatsatos P, Shrier I, Lamoureux E, Szilagyi A. Meta-analysis of outcome of cytomegalovirus colitis in immunocompetent hosts. Dig Dis Sci 2005;50(4):609-16.
4. Chetty R, Roskell DE. Cytomegalovirus infection in the gastrointestinal tract. J Clin Pathol 1994;47(11):968-72.
5. Crowley B, Dempsey J, Olujohungbe A, Khan A, Mutton K, Hart CA. Unusual manifestations of primary cytomegalovirus infection in patients without HIV infection and without organ transplants. J Med Virol 2002;68(2):237-40.
6. Goodgame RW. Gastrointestinal cytomegalovirus disease. Ann Intern Med 1993;119(9):924-35.
7. Bobak DA. Gastrointestinal infections caused by cytomegalovirus. Curr Infect Dis Rep 2003;5(2):101-7.
8. Hinds R, Brueton MJ, Francis N, Fell JM. Another cause of bloody diarrhoea in infancy: cytomegalovirus colitis in an immunocompetent child. J Paediatr Child Health 2004;40(9-10):581-2.
9. Carter D, Olchovsky D, Pokroy R, Ezra D. Cytomegalovirus-associated colitis causing diarrhea in an immunocompetent patient. World J Gastroenterol 2006;12(42):6898-9.
10. Siegal DS, Hamid N, Cunha BA. Cytomegalovirus colitis mimicking ischemic colitis in an immunocompetent host. Heart Lung 2005;34(4):291-4.
11. Ng FH, Chau TN, Cheung TC, Kng C, Wong SY, Ng WF, Chan E, Lai ST, Yuen WC, Chang CM. Cytomegalovirus colitis in individuals without apparent cause of immunodeficiency. Dig Dis Sci 1999;44(5):945-52.
12. Bloomfeld RS. Are we missing CMV infections in patients hospitalized with severe colitis? Inflamm Bowel Dis 2001;7(4):348-9.
13. Streetz KL, Buhr T, Wedemeyer H, Bleck J, Schede I, Manns MP, Goke MN. Acute CMV-colitis in a patient with a history of ulcerative colitis. Scand J Gastroenterol 2003;38(1):119-22.
14. Lockwood MR, Liddle J, Kitsanta J. Cytomegalovirus colitis - an unusual cause for diarrhoea in an elderly woman. Age Ageing 2006;35(2):198-200.
15. Lew EA, Poles MA, Dieterich DT. Diarrheal diseases associated with HIV infection. Gastroenterol Clin North Am 1997;26(2):259-90.
16. Klauber E, Briski LE, Khatib R. Cytomegalovirus colitis in the immunocompetent host: an overview. Scand J Infect Dis 1998;30(6):559-64.
17. Mattes FM, McLaughlin JE, Emery VC, Clark DA, Griffiths PD. Histopathological detection of owl's eye inclusions is still specific for cytomegalovirus in the era of human herpesviruses 6 and 7. J Clin Pathol 2000;53(8):612-4.
18. Tsai HL, Huang CK, Cho G, Chen GH, Yang MD. Cytomegalovirus colitis in an immunocompetent old woman successfully treated with ganciclovir: a case report. Zhonghua Yi Xue Za Zhi (Taipei) 1996;57(4):289-92. (Abstract in English)
19. Coll PP, Pacala JT, Hamilton CW. Cytomegalovirus colitis in an older woman, successfully treated with ganciclovir. J Fam Pract 1992;34(6):772-5.
20. De la Hoz RE, Stephens G, Sherlock C. Diagnosis and treatment approaches of CMV infections in adult patients. J Clin Virol 2002;25(Suppl 2):S1-S12.
21. Nelson MR, Connolly GM, Hawkins DA, Gazzard BG. Foscarnet in the treatment of cytomegalovirus infection of the esophagus and colon in patients with the acquired immune deficiency syndrome. Am J Gastroenterol 1991;86(7):876-81.
22. Corrigan M, Cahill RA, Redmond HP. The immunomodulatory effects of laparoscopic surgery. Surg Laparosc Endosc Percutan Tech 2007;17(4):256-61.

**Author Information**

**Nicholas M. Szary, MD**

Department of Internal Medicine, Division of Gastroenterology, School of Medicine, University of Missouri Health Care

**Vanessa K. Kuwajima, MD**

Department of Internal Medicine, Division of Gastroenterology, School of Medicine, University of Missouri Health Care

**Peter P. Jiang, MD**

Department of Internal Medicine, Division of Gastroenterology, School of Medicine, University of Missouri Health Care

**Srinivas R. Puli, MD**

Department of Internal Medicine, Division of Gastroenterology, School of Medicine, University of Missouri Health Care

**Jack D. Bragg, DO**

Department of Internal Medicine, Division of Gastroenterology, School of Medicine, University of Missouri Health Care

**Matthew L. Bechtold, MD**

Department of Internal Medicine, Division of Gastroenterology, School of Medicine, University of Missouri Health Care