

# Gollop-Wolfgang Complex - A Rare Limb Deficiency Syndrome: Case Report And Review Of Literature

D Pandey, M Pai, J Nambiar, L Lewis, V Pandey

## Citation

D Pandey, M Pai, J Nambiar, L Lewis, V Pandey. *Gollop-Wolfgang Complex - A Rare Limb Deficiency Syndrome: Case Report And Review Of Literature*. The Internet Journal of Gynecology and Obstetrics. 2007 Volume 9 Number 1.

## Abstract

Limb deficiency disorders are rare, etiologically heterogeneous skeletal dysplasias; that occur as an isolated anomaly or as a part of a syndrome. The term – limb deficiency, incorporates both absence and size reduction of any of the 120 human limb bones, with around 205 identified abnormalities.

Congenital absence of tibia is a rare and severe lower limb malformation with an incidence of approximately 1:1,000,000 live births. Absence of tibia with ectrodactyly (lobster claw deformity) or tibial hemimelia with split hand/foot malformation (TH-SHFM) or Gollop-Wolfgang complex<sup>1</sup> is a rarer malformation with highly variable manifestations. The first case with this pattern of malformations was reported by Sir Ambroise Pare way back in 1575.<sup>2</sup> The full blown syndrome consists of aplasia of tibia and split hand/ split foot deformity.<sup>3</sup>

## CASE REPORT

A 25 year old primigravida was referred at 36 weeks gestation for intrauterine growth restriction (IUGR). IUGR was confirmed by ultrasound and Doppler studies. She was induced with prostaglandin E2 gel. In view of nonreassuring fetal heart rate she was taken up for emergency cesarean delivery. A term small for gestational age (SGA), male baby, weighing 1990 grams was born with multiple congenital abnormalities – right hand ectrodactyly (Fig: 1a, 1b), right foot ectrodactyly with absent talus (Fig: 2), right tibial aplasia, right short femur with posterior subluxated knee and penoscrotal hypospadias (Fig: 3). The baby cried immediately, was active with APGAR score 8 and 10 at 1 and 5 minutes respectively. X-ray confirmed skeletal abnormalities (Fig: 4a, 4b). This was a sporadic case in absence of family history of malformations. There was no internal organ anomaly on ultrasonographic evaluation, echocardiogram was also normal, and karyotyping was 46, XY.

## Figure 1

Figure 1a



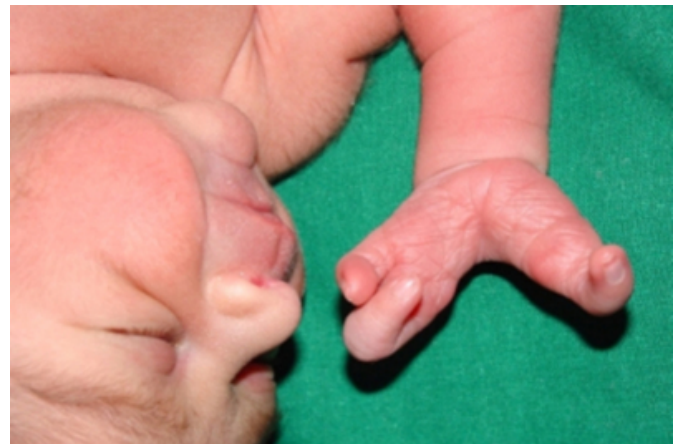

**Figure 2**  
Figure 1b



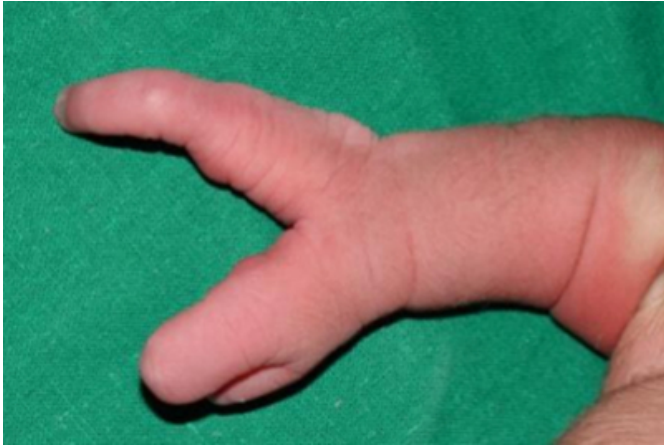

**Figure 3**  
Figure 2



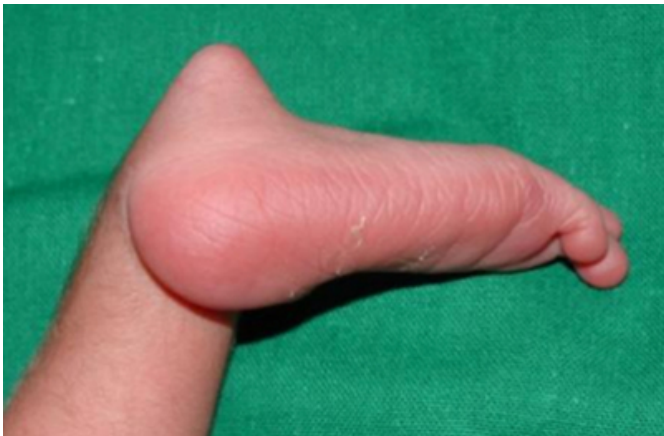

**Figure 4**  
Figure 3



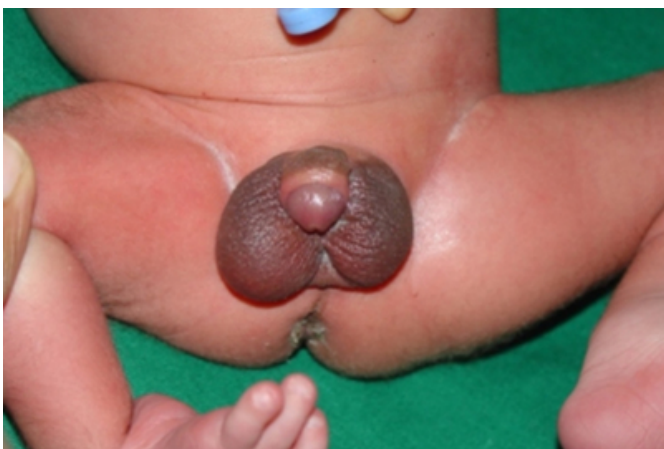

**Figure 5**  
Figure 4a



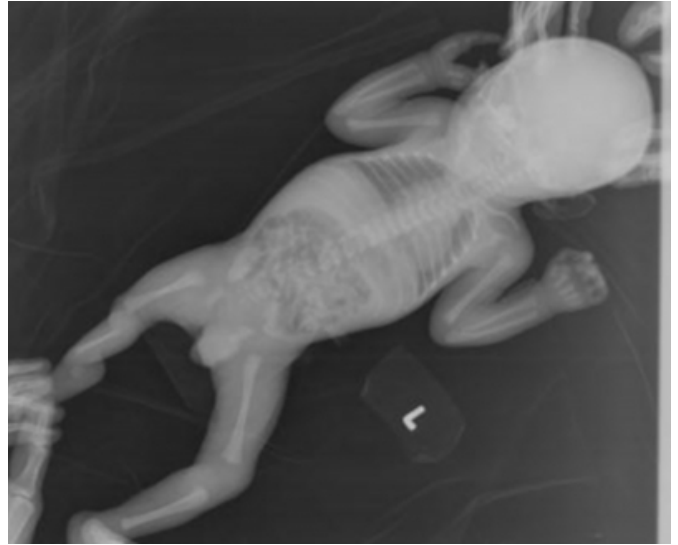

**Figure 6**  
Figure 4b



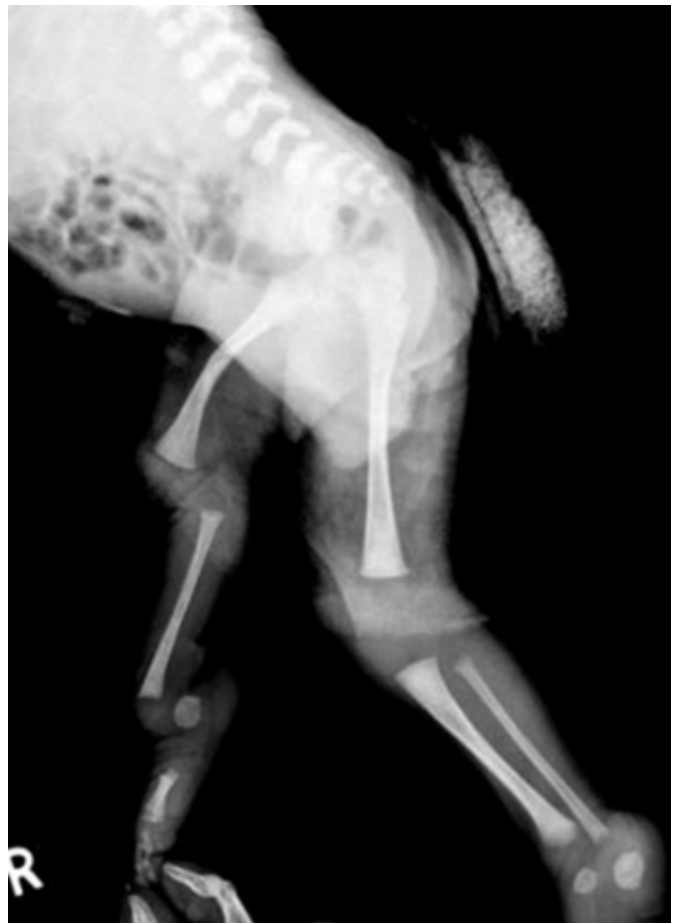

**DISCUSSION**

The human skeleton is a complex organ system comprising of 206 bones of different shapes and sizes. Its name is

derived from the Greek 'skeletos' meaning dried up.

Skeletal dysplasia, affecting around 4 million people worldwide is a heterogeneous group of more than 200 disorders, characterized by abnormalities of cartilage and bone growth - resulting in abnormal shape and size of the skeleton and disproportion of the bones. A cumulative international incidence of at least 1:5000 newborns has been estimated.<sup>4,5,6,7</sup>

Over the past 50 years the classification of skeletal dysplasia has evolved from purely clinical-pathological descriptions to a complex nosology that reflects many of their underlying molecular etiology. For simplification, it can be broadly classified into two main groups: osteochondrodysplasias and dysostoses. In osteochondrodysplasias, there is generalized abnormality in bone or cartilage. Dysostoses refers to malformations or absence of individual bones singly or in combination. These are mostly static and the malformations occur during blastogenesis (1st 8 weeks of embryonic life). This is in contrast to osteochondrodysplasias, which often present after this stage, has a more generalized skeletal involvement and continues to evolve as a result of active gene involvement throughout life.<sup>8</sup>

Making a diagnosis of skeletal dysplasia can be extremely easy on clinical grounds but it may be very difficult and easy to miss on routine anomaly scans done in the early second trimester. Despite the advances in the prenatal ultrasonography, diagnosis of specific skeletal dysplasia remains difficult, with the largest study reporting an accurate prenatal diagnosis by the referring physicians in less than one third of cases.<sup>9,10</sup> Technical difficulties in performing the ultrasound owing to an inconvenient fetal position, decreased amount of liquor, maternal obesity and late gestational age at examination may interfere with an accurate diagnosis.

Although there are reports of prenatal diagnosis of skeletal dysplasia as early as the end of first trimester<sup>11</sup>, diagnosis is usually made during the second and third trimester.<sup>12,13</sup> Now more cases are likely to be detected prenatally because the new American Institute of Ultrasound in Medicine (AIUM) performance guidelines for second trimester obstetric sonography include views of all extremities.<sup>14</sup> According to the guidelines, at the 18–23-week scan, the three segments of each extremity should be visualized, though it is necessary to measure only the length of one femur. The first clue to most skeletal dysplasias is the identification of a short femur.<sup>15</sup>

With the use of high resolution ultrasound, definitely there has been an increased awareness of exceptional, but detectable skeletal malformation syndromes. However an accurate diagnosis is essential for genetic counseling, for pediatric orthopedic counseling and management of the pregnancy.<sup>16,17</sup> So in high risk cases or if the abnormality is suspected in routine scan it is imperative to proceed with 3D ultrasound or even fetal MRI, as some of the skeletal dysplasias are lethal, so that the decision to terminate pregnancy can be taken at the earliest.

Tibial aplasia-ectrodactyly syndrome is one of the most severe defects involving the extremities. The mode of inheritance appears to be autosomal dominant with reduced penetrance.<sup>18</sup> As it is a non lethal condition, compatible with near normal life and a fair prognosis with orthopedic corrective measures, even after prenatal diagnosis, standard obstetrical management is not altered.

### **ACKNOWLEDGEMENT**

Garima , Asha Shanbag, Archana Devi

### **CORRESPONDENCE TO**

Dr Deeksha Pandey Assistant Professor Department of Obstetrics & Gynecology, Kasturba Medical College & Hospital, MANIPAL – 576104 INDIA E-mail: deekshiiiobg@rediffmail.com Phone: 91-820-2571201 Extn: 22211/22591 91-820-2571758 Mobile: 91-9844872813

### **References**

1. Raas-Rothschild A, Nir A, Ergaz Z, Bar Ziv J, Rein AJ. Agenesis of tibia with ectrodactyly/Gollop-Wolfgang complex associated with congenital heart malformations and additional skeletal abnormalities. *Am J Med Genet.* 1999 Jun 4; 84(4):361-4.
2. Kenneth Lyons Jones. Tibial aplasia ectrodactyly syndrome. In: Smith's recognizable patterns of human malformations, 6th edition. Elsevier Saunders, 1997; 354-355.
3. Majewski F, Küster W, ter Haar B, Goecke T. Aplasia of tibia with split-hand/split-foot deformity. Report of six families with 35 cases and considerations about variability and penetrance. *Hum Genet.* 1985;70(2):136-47.
4. Camera G, Mastroiacovo P. Birth prevalence of skeletal dysplasias in the Italian multicentric monitoring system for birth defects. In *Skeletal Dysplasias*. Papadatos CJ, Bartsocas CS (eds.). Alan R Liss, New York. 1982; 441-449.
5. Connor JM, Connor RAC, Sweet EM. Lethal neonatal chondrodysplasias in the West of Scotland 1970-1983 with a description of thanatophoric, dysplasia like, autosomal recessive disorder, Glasgow variant. *Am J Med Genet.* 1985; 22:243-253.
6. Cadle RG, Dawson T, Hall BD. The prevalence of genetic disorders, birth defects and syndromes in central and eastern Kentucky. *J Ky Med Assoc.* 1996; 94: 237-241.
7. Stoll C, Dott B, Roth MP, Alembik Y. Birth prevalence rates of skeletal dysplasias. *Clin. Genet.* 1989;35:88-92.

8. Silience DO. Disorders of bone density, volume and mineralization. In: Emery and Rimoin's Principles and Practice of Medical Genetics. 4th edition. Rimoin DL, Connor JM, Pyeritz R, Korf B (editors). Edinburgh: Churchill-Livingstone. 2002; 4116-4115.
9. Sharony. R, Browne C, Latchman R S et al. Prenatal diagnosis of skeletal dysplasias. Am J Obstet Gynecol 1993;169:668-675.
10. Rimoin DL, Krakow D. skeletal dysplasia in new Med: Diagnosis and treatment of unborn child. Reddick, Fla, Idelson-Gnocchi, 1999;63-65.
11. Bronshtein M, Keret D, Deutsh M, Liberson A, Bar Chava I. Transvaginal detection of skeletal anomalies in the first and early second trimester. Prenat Diagn 1993;13: 597-601.
12. Conclaves L, Jeanty P. Fetal biometry of skeletal dysplasias: a multicentric study. J Ultrasound Med 1994; 13:977-985.
13. Rasmussen SA, Biebar FR, Benacerraf BR, Lachman RS, Rimoin DL, Holmes LB. Epidemiology of osteochondrodysplasias: changing trends due to advances in prenatal diagnosis. Am J Med Genet 1996; 61:49-58.
14. American Institute of Ultrasound in Medicine. AIUM practice guideline for the performance of an antepartum obstetric ultrasound examination. J Ultrasound Med 2003; 22:1116-1125.
15. Rlly RA, Golbus MS, Carey JC, Hall JG. Short limbed dwarfism: ultrasonographic diagnosis by measurement of fetal femoral length. Radiology; 1981;138: 653-656.
16. Castilla E.E., Cavalcanti D.P., Dutra M.G., Lopez-camelo J.S., Pae J.E., Gadow E.G.- Limb reduction defects in south americ. Br J Obstet Gynaecol 1995;102:393-400.
17. Stoll C., Alembik Y., Dott B., Roth M.P. Evaluation of prenatal diagnosis of limb reduction defects by a registry of congenital anomalies. Prenat Diagn 1994; 14 : 781-6.
18. Mohammed Naveed1, Mahmoud Taleb Al Ali1, Sabitha K. Ectrodactyly with Aplasia of Long Bones (OMIM 119100) in a Large Inbred Arab Family with an Apparent Autosomal Dominant Inheritance and Reduced Penetrance: Clinical and Genetic Analysis Am J Med Genet A. 2006 Jul 1;140(13):1440-6.

**Author Information**

**Deeksha Pandey, MS**

Assistant Professor of Obstetrics & Gynecology, Kasturba Medical College & Hospital

**Murlidhar V. Pai, MD**

Professor of Obstetrics & Gynecology, Kasturba Medical College & Hospital

**J. Nambiar, MD**

Associate Professor of Obstetrics & Gynecology, Kasturba Medical College & Hospital

**Leslie Lewis, MD**

Associate Professor of Pediatrics, Kasturba Medical College & Hospital

**Vivek Pandey**

Assistant Professor of Orthopedics, Kasturba Medical College & Hospital