

# Isolated Left Ventricular Noncompaction with Normal Systolic Function in a Middle-age Woman

N Samiei, M Farahani

## Citation

N Samiei, M Farahani. *Isolated Left Ventricular Noncompaction with Normal Systolic Function in a Middle-age Woman*. The Internet Journal of Cardiology. 2005 Volume 3 Number 1.

## Abstract

Isolated left ventricular noncompaction (LVNC) is a rare congenital cardiomyopathy, which is characterized by excessively prominent trabecular meshwork and deep intratrabecular recesses. Common clinical presentations include: systolic and diastolic dysfunction, systemic embolism, ventricular arrhythmia(1). In this case we report a case of 42-year-old woman with history of embolic events and with the diagnosis of LVNC with preserved left ventricular systolic function.

## CASE REPORT

A 44 year-old woman was referred to our echo lab evaluating the source of retinal emboli. She was suffering from retinal emboli (ischemic events) from 3 years ago and transthoracic and transesophageal echocardiography was done for her for two times before this admission, but no positive finding was made. Her vital signs were stable and cardiac auscultation was normal. Other physical examination findings were unremarkable. Electrocardiography showed normal sinus rhythm, normal PR and QRS duration. Chest X ray was within normal. Two dimensional echocardiography showed normal left ventricular size with normal systolic function (LVEF=50-55%) with prominent trabeculations in the LV apex and posterolateral walls. Communication between these recesses and LV cavity was evident with color flow imaging and noncompacted/compacted layer ratio=2.1(fig 1)

Echocardiography findings were consistent with criteria of LVNC. Our patient had history of embolic events that the last one occurred 2 weeks before this admission.

## Figure 1

Figure 1: multiple trabeculation and deep recesses



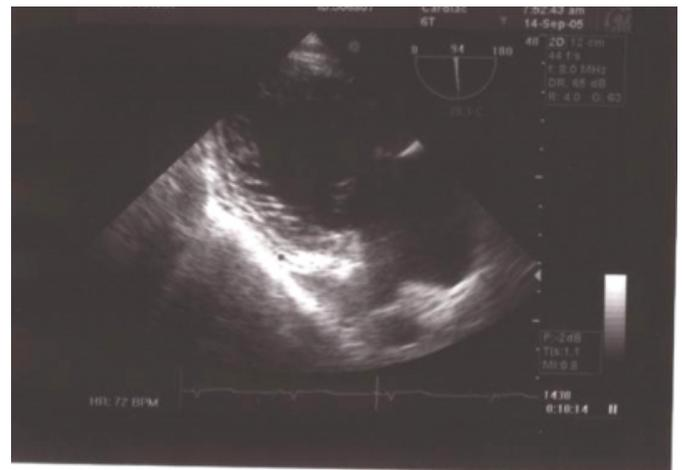

## DISCUSSION

Isolated ventricular noncompaction (LVNC) is a rare disorder of endomyocardial morphogenesis (2). It is characterized by prominent trabeculations with deep intratrabecular recesses and impaired ventricular systolic function in the absence of associated congenital heart disease (3). The disorder is believed to occur because of arrest of compaction of the loose interwoven mesh of myocardial fibers normally seen during development. Genetic mutations have been identified as a possible cause of LVNC (4). Most patients with LNC present with congestive heart failure and the diagnosis is made by echocardiography. 4 clear cut echocardiographic criteria: 1) absence of coexisting cardiac abnormalities 2) a two layered structure of the left ventricular wall with the end systolic ratio of noncompacted to

compacted layer >2 3) finding this structure in the apical and mid ventricular areas 4) blood flow directly from the ventricular cavity into deep intertrabecular recess (3). Magnetic resonance imaging (MRI) may also be helpful and in Alhabshan study MRI provided better delineation of the extent of the abnormal trabeculation in patients with noncompaction of the left ventricular myocardium. It was particularly useful when the myocardial involvement was subtle (6). There are few reports of isolated left ventricular noncompaction with preserved systolic function (7). Our patient presented with history of recurrent embolic events with no positive clinical finding in two previous echocardiography that was done for her. But the last echocardiography showed LVNC with preserved systolic function. LVNC is associated with a poor prognosis and most deaths are due to ventricular arrhythmia and heart failure, this patient was in middle age with preserved systolic function and no history of arrhythmia. Here are some questions that should be answered that whether preserved systolic function in LVNC can dislodge small thromboses that are made in deep recesses more than patients with depressed LV function and these patients are much more prone to embolic events than arrhythmia and heart failure.

There are no specific modalities of treatment for LVNC, but systemic anticoagulation should be administered routinely for these patients.

### **References**

1. Oechslin EN, Attenhofer Jost CH, Rojas JR, Kaufmann PA, Jenni R. Long term follow up of 34 adults with isolated left ventricular noncompaction: a distinct cardiomyopathy with a poor prognosis. *J Am Coll Cardiol* 2000;35:493-500
2. Pignatelli RH, McMahan CJ, Dreyer WJ, Denfield SW, Price J, Belmont JW, et al. Clinical characterization of left ventricular noncompaction in children, A relatively common form of cardiomyopathy. *Circulation* 2003;108:2672-2678.
3. Chin TK, Perloff LJ, Williams RG, Jue K, Mohrmann R. Isolated noncompaction of left ventricular myocardium: a study of eight cases. *Circulation* 1990;82:507
4. Mc Mahan CJ, Chang AC, Pignatelli RH, Miller-Hance WC, Eble BK, Towbin JA, Danfield SW. Left ventricular noncompaction cardiomyopathy in association with trisomy 13. *Pediatr Cardiol* 2004 Nov 18
5. Jenni R, Oechin E, Schneider J, et al. Echocardiographic and pathoanatomical characteristics of isolated left ventricular noncompaction: a step towards classification as a distinct cardiomyopathy. *Heart* 2001;86:666-671
6. Ichida F, Hamamichi Y, Miyawaki T, et al. Clinical features of isolated noncompaction of the ventricular myocardium. *J Am Coll Cardiol*, 1999;34:233-240
7. Aras D, Tufekcioglu O, Topaloglu S, Ergun K. Preserved systolic function with isolated left ventricular noncompaction in an elderly patient. 2005, *Eur J Echocardiography* 2005-09-30

**Author Information**

**Niloufar Samiei, M.D.**

Department of Echocardiography, Shahi Rajaei Heart Center

**Maryam Moshkani Farahani, M.D.**

Department of Echocardiography, Shahi Rajaei Heart Center